

Transgenic *Polyoma Middle-T* Mice Model Premalignant Mammary Disease¹

Jeannie E. Maglione,² Drew Moghanaki,² Lawrence J. T. Young,² Cathyrne K. Manner, Lesley G. Ellies, Sasha O. Joseph, Benjamin Nicholson, Robert D. Cardiff,^{2,3} and Carol L. MacLeod^{2,3}

Department of Medicine, Cancer Center, School of Medicine, University of California, San Diego, La Jolla, California 92093 [J. E. M., D. M., C. K. M., L. G. E., S. O. J., B. N., C. L. M.], and Center for Comparative Medicine, Schools of Medicine and Veterinary Medicine and the Department of Pathology, University of California, Davis, Davis, California 95616 [L. J. T. Y., R. D. C.]

ABSTRACT

Mice transgenic for the *Polyomavirus middle T* (*PyV-mT*) gene have been widely used to study mammary tumorigenesis and metastasis. Although numerous molecular insights were gained from the analysis of these transgenic malignant tumors, the early events leading to malignant transformation have not been systematically investigated nor has the biological potential of hyperplastic lesions been documented. This paper presents the first comprehensive histopathological characterization of transgenic *PyV-mT* hyperplasias together with classical transplantation experiments designed to test the growth potential of these lesions. Moreover, stable hyperplastic outgrowth lines were established as a tool to study premalignant *PyV-mT*-induced hyperplasias in detail. Each line has a different tumor latency, indicating that *PyV-mT*-induced hyperplasias, like early proliferative lesions seen in the human breast, are heterogeneous with respect to their malignant potential. Our results settle a controversy; they establish that *PyV-mT* gene expression alone is insufficient to induce tumors and that additional events are required for tumorigenesis and metastasis. These results support the use of *PyV-mT* transgenic mice as a model for investigating the multistep progression of malignant mammary tumorigenesis and metastasis.

INTRODUCTION

A more complete understanding of the biology of hyperplastic epithelial lesions is clearly essential for improving intervention and treatment of human breast disease. The current method for diagnosing breast disease is based on histopathology (1), whereas prognosis and decisions concerning treatment rely on epidemiological studies that correlate specific histopathological findings with clinical outcomes (2, 3). The lack of knowledge regarding the malignant potential of hyperplastic lesions continues to hamper accurate prediction of clinical outcomes. The lack of certainty regarding which cells will become malignant impedes the development of treatments designed to target premalignant cells. However, human investigations remain limited to retrospective study designs that provide only relative risk statistics. Therefore, it is critical to augment human retrospective studies with detailed analyses of premalignant lesions that include both histology and biological experiments testing growth behavior (4–7).

Genetically engineered mice have emerged as powerful tools for investigating neoplastic progression within an intact array of host factors that are not present in *in vitro* models (8–10). An important goal of the research community is to translate information gained

from studying transgenic mouse models into useful clinical applications. To address the need for a more comprehensive and uniform analysis of mammary lesions in transgenic models, a panel of expert pathologists was convened by the National Cancer Institute at Annapolis, MD (6). The panel recommended that diagnostic nomenclature of transgenic lesions in mice be based on similar morphological, immunohistochemical, and biological criteria so that direct comparisons among mouse models and with humans would be possible. The use of the term MIN⁴ was proposed for premalignant lesions associated with cancer, with the *proviso* that their premalignant properties be confirmed using classical mammary gland transplantation experiments (6).

Although multistep transgenic models of tumorigenesis and progression are particularly useful in the study of premalignant lesions, characterization of early proliferative lesions is not yet complete. A recent literature review of the histopathological and biological properties of premalignant mammary lesions in transgenic mice identified 70 papers describing potential premalignant lesions (5). Few contain mammary transplantation experiments and none fulfill the rigorous requirements proposed by the pathology panel for the diagnosis of MIN (6).

One widely used transgenic model of mammary tumorigenesis expresses the *PyV-mT* antigen (10). Tumor induction is so rapid in *PyV-mT* transgenic mice that some investigators have postulated that there is no intermediate stage of tumorigenesis, and transgene expression alone is sufficient for mammary epithelial cell transformation (11–15). Further, the expression of the *PyV-mT* transgene in endothelial cells has been reported to cause a single-step transformation (16). However, the presence of focal atypias within the *PyV-mT* mammary gland is consistent with a multistep model in which additional molecular events are required (17). The *in vivo* growth properties of these early proliferative lesions had not previously been studied (5) and it has not been clear whether *PyV-mT* transgenic mice serve as a model for single-step or multistep transformation (10, 13, 15). In fact, these focal hyperplastic *PyV-mT* lesions had not been investigated for potential heterogeneity in their capacity to produce malignancy.

This paper provides a comprehensive histopathological and biological analysis of early proliferative lesions found in this widely used mammary cancer model. It is the first, in a transgenic model, that completely fulfills the Pathology Panel criteria for diagnosing MIN, and it provides a baseline for comparison with premalignant lesions in other models and in humans (5). Furthermore, a set of five different stable, HPO lines were established. The method of establishing HPO lines was pioneered by Kenneth B. DeOme *et al.* more than four decades ago (18), and it has been extensively used by Dan Medina *et al.* to isolate and study premalignant mammary tissues in other models of mammary disease (reviewed in Ref. 4). Thus far, HPO lines have not been used to study premalignant tissues in genetically engineered mouse models (5). The HPO lines are amenable to direct experimental

Received 4/2/01; accepted 9/18/01.

The costs of publication of this article were defrayed in part by the payment of page charges. This article must therefore be hereby marked *advertisement* in accordance with 18 U.S.C. Section 1734 solely to indicate this fact.

¹ This work was initiated by a generous gift from the Helen and Howard Goldfeder Fund and supported by NIH R01-CA81376 and California Breast Cancer Research Program Grants 5JB-0014 and 5JB-0134. B. N. was a Susan G. Komen Postdoctoral Fellow; D. M. was a Howard Hughes Medical Institute Research Medical Student Fellow; C. K. M. is a Howard Hughes Medical Institute Predoctoral Fellow; J. M. is supported by the NIH/Medical Scientist Training Program; L. G. E. is supported by National Cancer Institute Grant K08CA88035; C. L. M. is a Clayton Foundation Investigator, and the work was conducted, in part, by the Clayton Foundation for Research, California Division.

² These authors contributed equally to this work.

³ To whom requests for reprints should be addressed, at University of California, San Diego, UCSD Cancer Center, 9500 Gilman Drive, La Jolla, CA 92093-0064. Phone: (858) 534-7251; E-mail: cmaclod@ucsd.edu.

⁴ The abbreviations used are: MIN, mammary intraepithelial neoplasia; *PyV-mT*, Polyomavirus middle-T; HPO, hyperplastic outgrowth; IHC, immunohistochemistry; CK-8, cytokeratin 8; SMA, smooth muscle actin; ER, estrogen receptor; WAP, whey acidic protein; OPN, osteopontin; PgR, progesterone receptor; CK-14, cytokeratin 14.

manipulation and will facilitate analyses that are needed to augment data from human retrospective studies. Distinct tumor incidence among these lines reveal that *PyV-mT*-induced MIN, such as early proliferative lesions seen in the human breast, are heterogeneous with respect to their malignant potential. Our results provide comprehensive evidence that *PyV-mT* mice have premalignant hyperplastic foci that require additional “hits” before malignancy is acquired. The data firmly establish the utility of the *PyV-mT* system for the study of the multistep progression of mammary lesions from normal through hyperplasia to malignancy and metastasis. The growth behavior of the individual HPO lines clearly document that they are heterogeneous with respect to their malignant potential.

MATERIALS AND METHODS

Mice. FVB mice, expressing *PyV-mT* antigen under control of the mammary-specific mouse mammary tumor virus long terminal repeat promoter, were provided by Prof. William J. Muller (McMaster University, Hamilton, Ontario, Canada). All mice were bred and maintained in a University of California, San Diego (San Diego, CA), vivarium according to NIH guidelines and were killed by CO_2 inhalation.

Whole Mounts and IHC. Mammary whole mounts were prepared as described (19). For microscopic analyses, glands fixed overnight in formalin, paraformaldehyde, or Bouin's reagent, were paraffin-embedded and sectioned to 5 μm . H&E staining and appropriate IHC or *in situ* hybridization were performed. Antigen retrieval was accomplished by microwaving in citrate buffer. IHC studies used anti-CK-8 (PH19211.xs; Binding Site; 1:300), anti-CD14 (PH504; Binding Site; 1:200), anti-SMA (A-2547; Sigma Chemical Co.; 1:1000), antilaminin (L-9393; Sigma Chemical Co.; 1:1000), anti-ER α (SC542; Santa Cruz Biotechnology; 1:1000), anti-OPN (AF808; R&D Systems; 1:800), anti-WAP (Dr. Lothar Henninghausen; NIH; 1:4000; Ref. 20), anti-p53 (PH507.xs; Binding Site; 1:1000), anti-Ki-67 (CNLki67p; Novo Castro; 1:1800), anti-CD31 (SC-1506; Santa Cruz Biotechnology; 1:200), anti-Polyomavirus T-ag (Ab-4; Oncogene Research; 1:15), and anti-PGR (A0098; Dako; 1:1800; Ref. 21). Anti-SMA was amplified and detected using ARK (Dako). Other antibodies were amplified and detected using the Vector ABC kit. A digoxigenated *PyV-mT* antisense probe (Dr. Robert Oshima, Burnham Institute, La Jolla, CA), was detected as a blue signal using anti-digoxigen-coupled alkaline phosphatase (22). Images were captured using a Kontron camera model 8102 on an Olympus BH2 microscope, digitized using Photoshop 6.0 with the Kontron ProgRes “plug-in” module, color enhanced, balanced for contrast, and printed using a Kodak 8650 dye sublimation printer. Images of nuclei were captured with a Kontron digital camera and analyzed using Image Pro Plus 4.1 (Media Cybernetics), internal programs, and statistical packages.

Primary Lesion Transplantation. Donor tissue from zones 3 and 4 of the inguinal mammary glands of anesthetized *PyV-mT*^{+/-} female mice 8 weeks of age was isolated with IP injections of xylazine/ketamine. One mm³ tissue segments were transplanted into the inguinal mammary fat pads of nontransgenic FVB female mice 3 weeks of age that were either cleared of epithelium as described (18, 23) or left with intact growing epithelium.

Generation and Characterization of HPO Lines. Specific mammary gland lesions from zone 4 of a female *PyV-mT*^{+/-} mouse 8 weeks of age were visualized under a dissecting scope, and 1-mm³ tissue segments were surgically isolated and transplanted into cleared mammary fat pads as described above. Recipients were monitored weekly for palpable tumors. At 6–12-week intervals, nonmalignant tissue was selected and retransplanted into cleared mammary fat pads and also s.c. at intervals to test malignant potential. At the fourth generation, each of five established HPO lines were transplanted bilaterally into 10–11 gland-cleared recipient fat pads and monitored weekly for palpable tumors, and fat pads bearing palpable tumors were surgically removed. At 14 weeks and at 21 weeks, all surviving mice were surgically examined under a dissecting microscope for evidence of malignancy. If no tumor was evident, weekly examination resumed. Twenty tumors emerging from HPO tissues were s.c. transplanted to test malignant status. Lungs were examined grossly at autopsy for evidence of metastasis.

Angiogenesis. Anesthetized mice were exsanguinated with whole-body PBS perfusion using a flow pump (Control Co., Houston, TX) and, without

pause, reperfused with black India ink (Sanford No. 4418; 1:10 in PBS). Fat pads were prepared as whole mounts (19). Selected tissues were embedded in paraffin, sectioned, and counterstained with eosin. For anti-CD31 staining, 5- μm frozen sections were fixed in 2% formalin and stained with anti-CD31 (01951A; PharMingen) at 1:200. Images ($\times 20$; Leica DMLB microscope) were captured with a SPOT RT Real Time digital camera (Diagnostic Instruments, Sterling Height, MI), imported into Photoshop 6.0 (Adobe, Inc.), and analyzed as described (24), except the data were normalized to the epithelial area.

RESULTS

Development of Focal Atypical Lesions. *PyV-mT* transgenic female mice exhibited palpable tumors beneath the nipple of several mammary glands by the fifth week of life (25). Multifocal areas of mammary hyperplasia with atypia were described previously in the *PyV-mT* gland (13). To study these hyperplasias, whole-mount preparations of inguinal mammary glands from virgin females were analyzed. For descriptive purposes, mammary glands were divided into four topographical zones (Fig. 1).

Regardless of age, a gradation of focal atypical lesions was always apparent. The advancing ductal tree seemed normal, whereas the older, more proximal ducts exhibited hyperplastic foci. Zones 1 and 2 generally had more and larger foci than zones 3 and 4. However, by 9 weeks, the entire gland sometimes had too many coalescing cellular masses to count. A majority of the small lesions visible in zones 3 and 4 were cystic out-croppings arising along or at the ends of ducts (Fig. 1B). Most were lined by a thickened, papillary epithelium that had smooth outlines, suggesting noninvasive growth (Fig. 1C, arrow C). In older animals, larger lesions were also present in zones 3 and 4. These lesions were frequently solid (Fig. 1C, arrow S).

Microscopic and Gene Expression Analysis. To identify the cell types present in the focal lesions and document their relative differentiation, inguinal mammary glands of *PyV-mT* mice 3, 5, 7, and 9 weeks of age were assessed by a combination of microscopic, morphometric, and immunohistochemical analyses and compared with

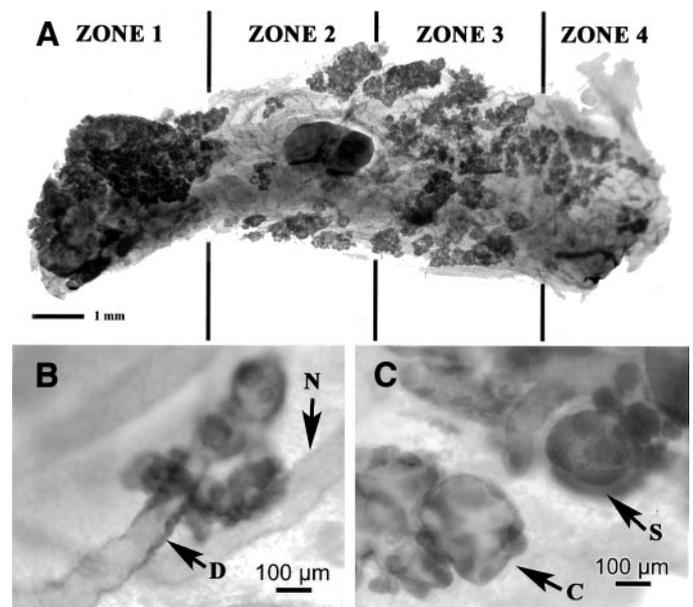

Fig. 1. *PyV-mT* mammary lesions/topographical zones. The inguinal mammary fat pad is divided into four topographical zones. The lymph node serves as a convenient guide, dividing the rest of the mammary fat pad roughly into halves. Note the solid invasive lesion in zone 1. Two bottom images, enlarged areas of the whole mount showing a cystic lesion (arrow C) and a solid lesion (arrow S). Early lesions start at the terminal ducts, which may have thickening of the duct lining (arrow D). Compare the thickness of this duct with that of a normal duct (arrow N).

normal nontransgenic virgin ducts, end buds, and prelactating mammary acini. To establish a baseline for comparison with other transgenic models as well as human breast disease, a modification of the recommended immunohistochemical panel was used (6). The antibodies were chosen to yield information about (a) transgene expression; (b) cytoplasmic differentiation; (c) cell proliferation; (d) nuclear characteristics; and (e) nonepithelial components including basement membrane and microvasculature. CK-8 is a differentiation marker used to identify epithelial cells (26). WAP (27) and OPN (28) are proteins expressed by differentiated secretory mammary epithelial cells and are commonly increased in prelactating mammary acinar tissue (Table 1). Several proteins commonly used in the diagnosis, grading, and prognosis of human breast cancer were included. For example, expression of the nuclear antigen Ki-67 is commonly assessed in both humans and mice to identify proliferating cells (29–31). ER, PgR, and p53 expression are routinely assessed in humans because they are important prognostic and predictive factors in human breast disease (31–33). Normal nontransgenic virgin ducts and end buds were compared with nontransgenic hyperplastic (prelactating) mammary acini, *PyV-mT*-induced MIN, and *PyV-mT*-induced tumors. Table 1 summarizes the results of immunohistochemical stains that identify changes in gene expression between normal and transgenic mammary tissue. Several pertinent findings are highlighted in the text below.

Mammary Epithelium: Morphological Heterogeneity. Noninvasive focal lesions were well developed by 5 weeks and could be classified into four subsets: (a) simple; (b) solid; (c) cystic; and (d) “mixed,” solid and cystic (Fig. 1). Simple lesions were observed microscopically as semicystic bulges along the ducts, containing one to several layers of atypical cells (Figs. 2 and 3). Occasionally these lesions had small glandlike structures with secondary lumens that were positive for WAP and OPN, indicating mammary secretory epithelial differentiation (Fig. 3). The configuration and staining characteristics of these lesions suggest that they may be abortive side buds.

Solid lesions were generally larger foci containing dense masses of atypical cells organized in nodular sheets. These lesions also contained OPN-positive cells. However, they did not contain central fluid-filled spaces. Cystic lesions varied in size and complexity (Figs. 2 and 3). Most were lined by a multilayered epithelium that was frequently papillary and contained WAP- and OPN-positive cells (Fig. 3). These lesions were uniformly associated with significant amounts of clear fluid containing both WAP and OPN (Fig. 3). Some cystic lesions were directly adjacent to or connected to one or more solid cell masses and were therefore classified as mixed solid and cystic.

Table 1 Relative expression of mammary markers

Immunohistochemical stains were performed to detect the presence of selected antigens, as noted. The relative intensities are recorded in a 4+/4+ scoring system based upon the intensity in a positive control slide for indicated tissue from nontransgenic FVB mammary glands (not bold) and from *PyV-mT*-induced MIN and tumors (bold).

	Duct	Terminal end bud	Prelactating acinus	Dysplasia (MIN)	Tumor
CK-8	4	4	4	3	var^a
CK-14	1	1	1	2	2
WAP	±	—	4	1	—
OPN	—	—	4	2	2
SMA	1	—	1	—	—
PgR	3	4	3	—	—
ER	1	2	2	2	var
p53	—	—	—	—	±
Ki-67	4	4	2	4	4
<i>PyV-mT</i>	—	—	—	2	4
c-erbB2	—	1	2	var	var
CD-31	—	—	—	var	—
Laminin	1	1	4	1	var

^a var, variable intensity.

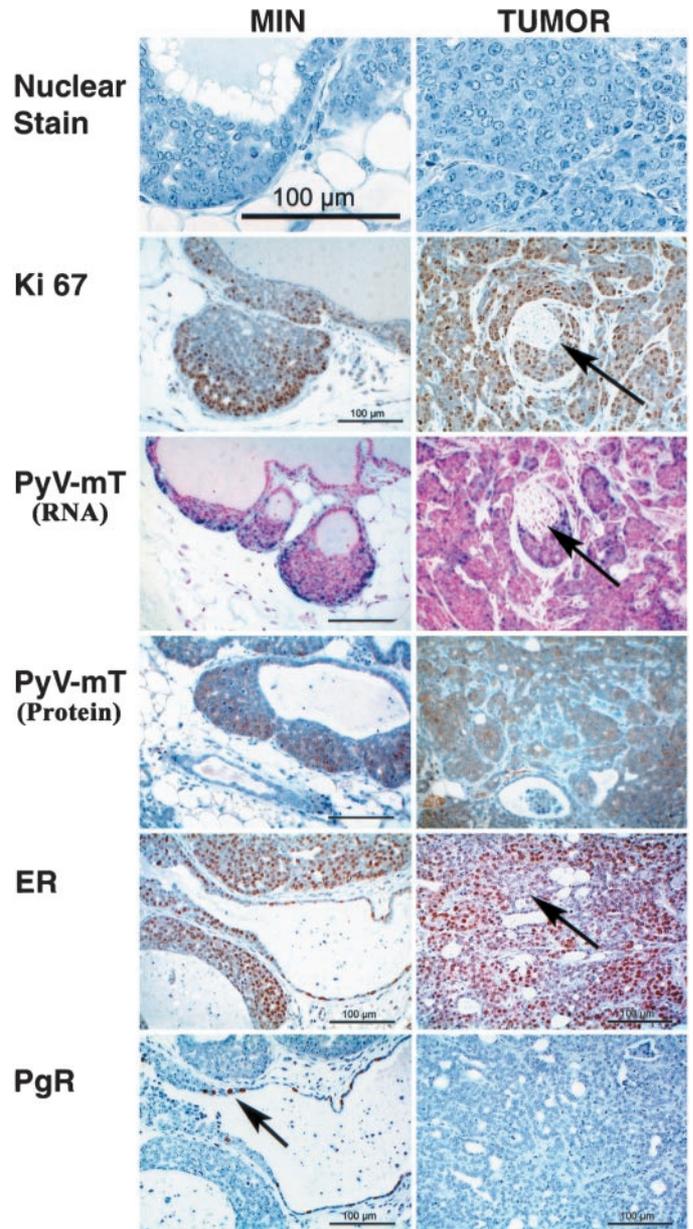

Fig. 2. MIN-tumor comparisons. Photo images of MIN and tumor in virgin female mice 9 weeks of age carrying the *PyV-mT* transgene. Top row, the cytological and organizational detail of *PyV-mT* MIN and tumor. Note that MIN cells are confined within a basement membrane but are multilayered and form ill-defined glands, whereas tumor cells are not surrounded by a basement membrane. The cycling Ki-67-positive cells in MIN lesions tend to be concentrated at the periphery. This expression pattern corresponds with the distribution of cells that are most highly positive for the *PyV-mT* RNA/antigen. Note that the tumor cells in sections identified with the *PyV-mT* RNA probe (blue staining) and Ki-67 surround a nerve fiber (arrows). Tumors have a more random *PyV-mT* RNA/protein and Ki-67 distribution pattern. The row of images stained for ER and PgR demonstrate that the MIN and tumor cells contain identifiable ER antigen within the nuclei. The ER pattern is variable, with patches of ER-negative cells (arrow). Some ductal cells stain for PgR (arrow), however, neither the MIN nor tumors have detectable levels of PgR antigen.

Transgene Expression. Regardless of morphology, the hyperplastic foci contained a peripheral, multilayered rim of solid cells that expressed higher levels of *PyV-mT*. Interestingly, the pattern of Ki-67-positive proliferating cells was similar to the pattern of transgene expression (Fig. 2).

Myoepithelial Changes. SMA and CK-14 expression were used to identify the myoepithelial cells surrounding normal mammary epithelium (Refs. 34 and 35; Table 1). However, CK-14 is also expressed in

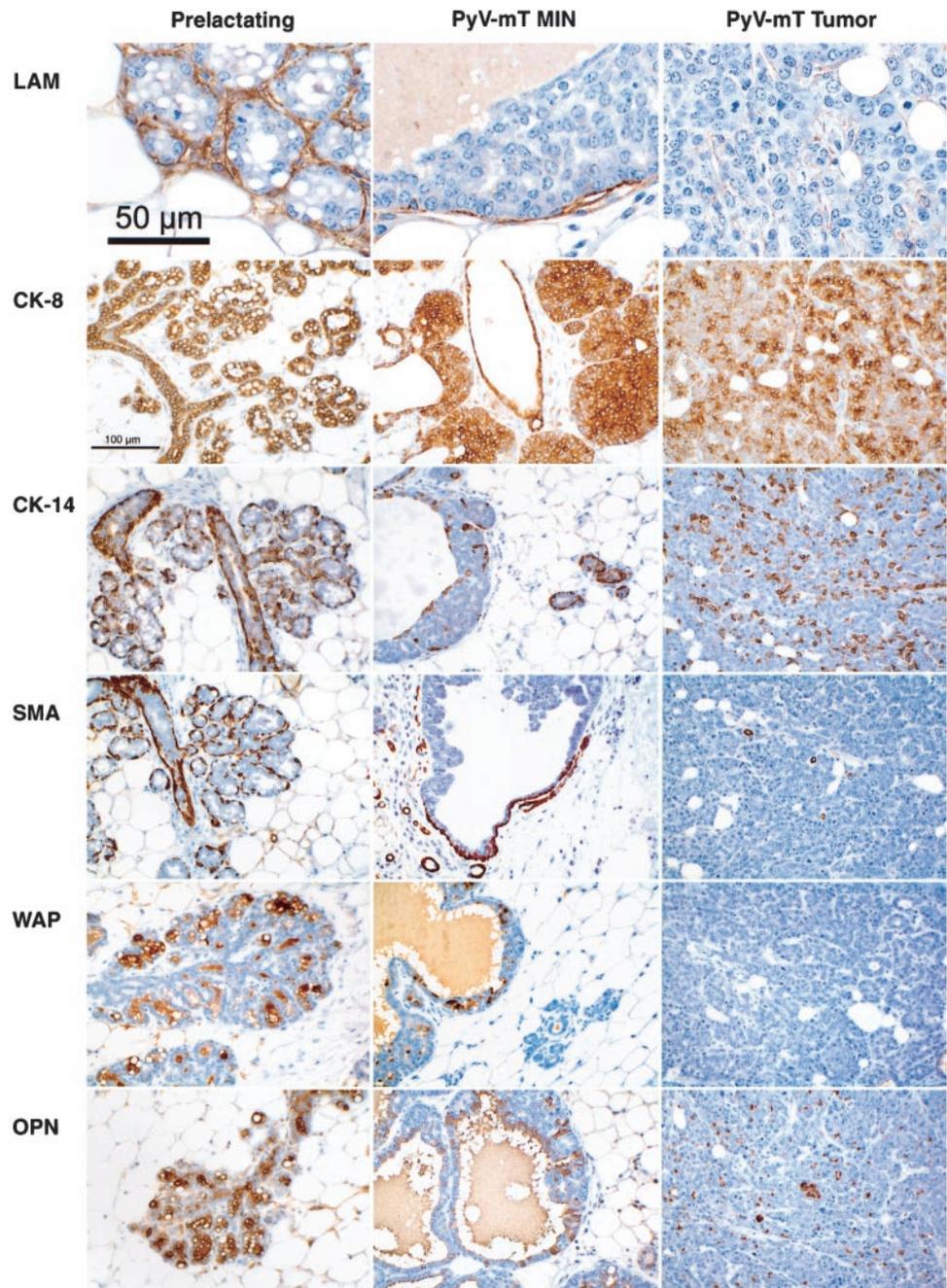

Fig. 3. IHC of *PyV-mT* MIN/tumors. Photo images of pre-lactating mammary gland (column 1), *PyV-mT* MIN (column 2), and *PyV-mT* mammary tumor (column 3) show the patterns of laminin staining, CK-8, CK-14, smooth SMA, WAP, and OPN. Note that CK-8 stains all epithelial cells in the pre-lactating and hyperplastic mammary gland but is variable in tumors. CK-14 is largely limited to the basal myoepithelium in normal mammary gland tissue. However, CK-14 appears in all layers, including the luminal surface, of MIN lesions and is randomly distributed in the tumor. In contrast, SMA-positive myoepithelium is absent in MIN and mammary tumors. SMA-positive cells remain only in the smooth muscles of the blood vessels and myoepithelium surrounding normal ducts. Both WAP- and OPN-positive cells are found in MIN. However, WAP falls below detectable levels in tumors.

some proliferating tumor cells (36). Without exception, atypical foci lacked detectable myoepithelium as measured by SMA (Fig. 3). Consistent with the hypothesis that CK-14 is a proliferation cytokeratin, some CK-14-positive cells were found scattered in the more solid lesions and tumors (Fig. 3) and within the myoepithelium of normal tissue (Table 1).

Basement Membrane. Laminin expression, used to identify the basement membrane surrounding noninvasive tissues, was present in nontransgenic ducts, end buds, and pre-lactating acini (Table 1), although it was reduced but detectable at the expansile margins of atypical foci (Fig. 3). In contrast, laminin stains revealed no basement membranes around tumor cells (Fig. 3). The presence of laminin suggests that the lesions are *in situ*, restrained by a basement membrane.

Nuclear Changes. Nuclear characteristics are used to describe and grade mammary lesions (37). Both AgNOR and Feulgen stains, as

well as analysis by flow cytometry, suggested that atypical hyperplastic lesions were primarily composed of diploid cells. The tumor cells analyzed by flow cytometry were also primarily diploid (data not shown). Focal *PyV-mT*-induced lesions generally contained relatively large nuclei with a coarse chromatin pattern and somewhat irregular nuclear outlines (Fig. 2 and 3). Some overlap in morphometric parameters was noted when these nuclei were measured and compared with nuclei in normal or malignant areas in the same tissue section. However, morphometric measurements were consistent with the trend toward increased size and pleomorphism observed by the pathologist. For example, the modal (mean) area of normal, hyperplastic, and tumor nuclei is 24.9 (23.0) μm^2 , 26.8 (30.0) μm^2 , and 39 (35.9) μm^2 , respectively. Furthermore, when compared with the nuclei of proliferating acinar cells in the pre-lactating glands of nontransgenic mice, nuclei in *PyV-mT*-induced atypical lesions had greater size variation and a higher proportion of Ki-67 positive cells.

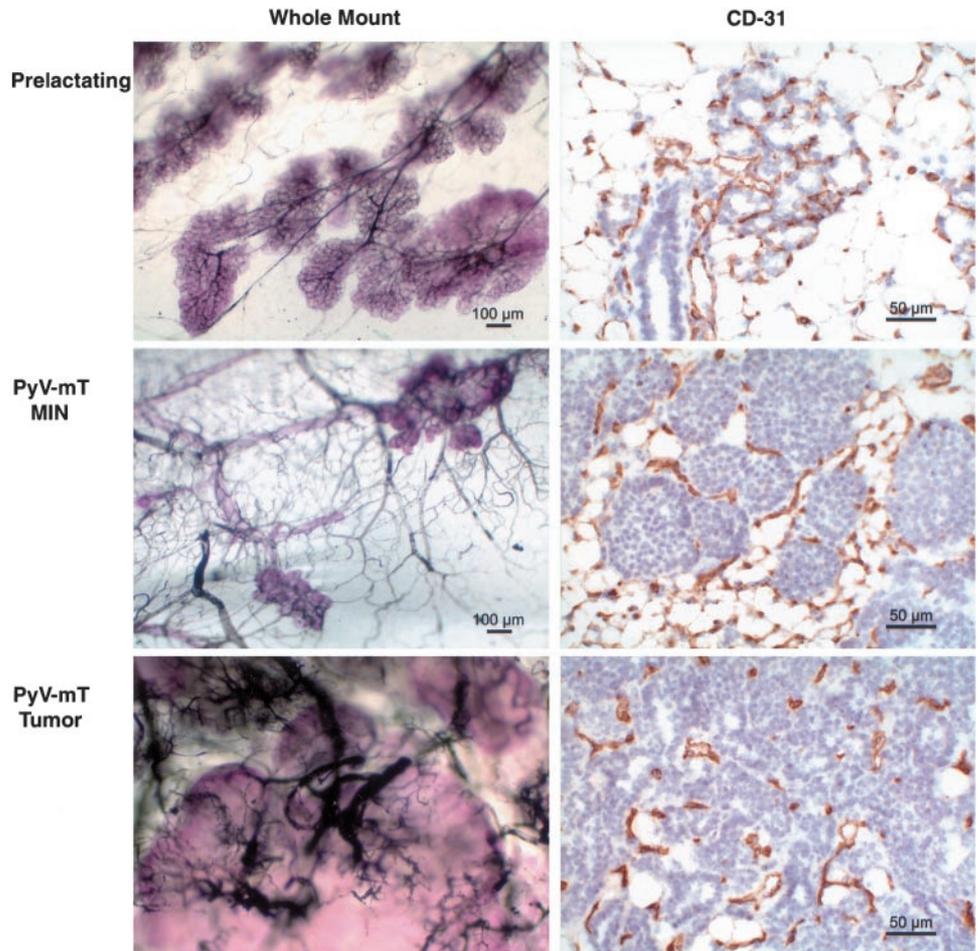

Fig. 4. Microvasculature of PyV-mT MIN/tumors. Photo images of India ink-injected whole mounts (*column 1*) and comparable frozen sections stained for CD31 (*column 2*) illustrating the three- and two-dimensional distribution of vessels in pre-lactating FVB/N mammary gland, PyV-mT MIN, and PyV-mT mammary tumor. Note the relative increases in vessel diameter and increased irregular distribution of the vessels in the whole-mount preparations (*column 1*). When seen in the two-dimensional sections (*column 2*), the number of vessels decreases relative to the epithelial area in the MIN and the tumors.

Vascularity. Blood vessels associated with atypical foci had larger diameters and displayed more irregular, tortuous courses (Fig. 4). In contrast, pregnancy-induced epithelial hyperplasia in nontransgenic mice is characterized by an evenly distributed network of fine vasculature (Fig. 4). The microvascular density expressed as the number of vessels/0.45 mm² microscopic field in nontransgenic pre-lactating mammary glands (89.8 ± 8.2) was higher than that of PyV-mT hyperplastic lesions (47.1 ± 6.4) or tumors (55.2 ± 1.6). Vessels associated with tumors were also larger in diameter and more tortuous than either pre-lactating or PyV-mT-induced hyperplasia.

Each group analyzed also differed in the average amount of epithelium filling the microscopic field. Interestingly, when normalized per 0.45 mm² of epithelium, the adjusted microvascular density of pre-lactating mammary glands (256.8 ± 21.8) was greater than that of hyperplasias (102.5 ± 12.8) or tumors (63.0 ± 2.0). These data suggest that despite evidence of angiogenesis, the atypical hyperplasias and especially the tumors are not adequately perfused. This interpretation was supported by the presence of necrotic areas within some tumors.

ER/PgR and p53 Expression. ER and PgR expression are important prognostic and predictive factors in human breast disease (31–33), although they have not been systematically documented in mouse models. Both receptors were expressed in nontransgenic mammary tissue (Table 1). Atypical lesions had low levels of detectable ER (Fig. 2, Table 1). There were, however, some patches of ER-negative cells within the lesions. PgR was detected in the ducts and acini of pre-lactating tissue as well as in the ducts and terminal end buds of normal virgin mammary tissue (Table 1). However, no PgR-positive cells

were found within atypical lesions or tumors. IHC screening for the tumor suppressor *p53* is routinely assessed in humans because mutations in *p53* are a strong indicator of prognosis (38). Many *p53* mutations result in a nonfunctional but more stable protein that accumulates to levels detectable by immunohistochemical methods. Thus, measuring *p53* protein expression by IHC is a relatively accurate surrogate method for detecting *p53* mutations (26). *p53* protein was not detected in nontransgenic mammary epithelium (Table 1). No evidence of *p53* staining was observed in the PyV-mT-induced hyperplasias, and it was detected in only 1 of 20 tumors.

Characteristics of Tumors. Tumors in PyV-mT mammary glands were poorly differentiated, as described previously (13), and they were frequently solid masses. Ki-67-positive proliferative cells were scattered throughout the mass (Fig. 2). Some tumor cells expressed high levels of PyV-mT, but the stain intensity was quite variable (Fig. 2 and Table 1). Similar to the atypical hyperplastic foci described above, tumors lacked organized myoepithelium (Fig. 3). Furthermore, OPN-positive cells were frequently scattered throughout the mass (Fig. 3), demonstrating that some cells retained secretory potential. In contrast to the atypical hyperplastic foci, tumors lacked detectable WAP (Fig. 3). Tumors also lacked organized basement membrane, suggesting invasive behavior.

Transplantation Studies. To determine whether the focal atypical hyperplasias described above were malignant, we subjected them to “test-by-transplantation” experiments. These experiments are the standard for testing the biological potential of putative precursor lesions in murine mammary tumor models (6). Malignant tissue will grow when transplanted to a location ectopic to the mammary fat pad.

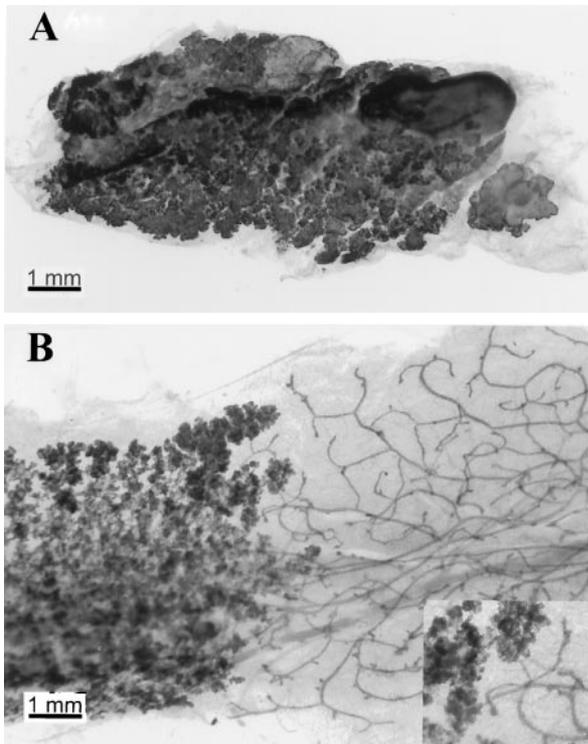

Fig. 5. Transplanted hyperplastic growth in an intact and cleared mammary fat pad. *A*, primary outgrowth of premalignant tissue. Hyperplastic foci isolated from zones 3 and 4 of transgenic mammary glands 8 weeks of age were transplanted into gland-cleared fat pads of syngeneic nontransgenic mice. After 10–17 weeks, noninvasive HPOs were observed in 64% (18 of 24) of recipient fat pads. Microscopic foci of solid, invasive tumors arose in continuity with the hyperplastic tissue (*arrow*), suggesting that these were premalignant tissues. *B*, primary outgrowth in intact fat pad. A fragment of *PyV-mT* hyperplastic mammary gland tissue was transplanted into zone 4 of an intact FVB female fat pad. When the *PyV-mT* mammary tissue grew to meet the FVB mammary gland, both tissues stopped growing, and the normal gland turned away from the transplant (*inset*). This experiment illustrates that the *PyV-mT* hyperplastic tissue has not gained total autonomy but still responds to normal tissue-growth inhibition.

In contrast, nonmalignant mammary tissue will not grow outside of the mammary fat pad (5).

Properties of Primary Outgrowths. Because palpable tumors were frequently located beneath the nipple, we reasoned that it might be easier to identify, isolate, and test putative premalignant tissue from zones distal to the nipple. Hence, foci isolated from zones 3 and 4 of transgenic mammary glands 8 weeks of age were transplanted both *s.c.* (ectopic) and into gland-cleared fat pads (orthotopic) of syngeneic nontransgenic mice. Whole-mount analysis revealed noninvasive HPOs in 64% (18 of 24) of transplant-recipient fat pads (Fig. 5). In contrast, no (0 of 14) tissues transplanted *s.c.* formed palpable tumors within a 10–17 week posttransplant window. These findings suggest that the tissues isolated and transplanted from zones 3 and 4 were hyperplastic but not malignant. Fifteen primary *PyV-mT* outgrowths were examined microscopically. They consisted primarily of cystic masses lined by multilayered, atypical epithelium with large, pleomorphic nuclei. However, some regions contained microscopic foci of solid, invasive tumors. These tumors arose in direct continuity with hyperplastic tissue and seemed to be emerging subsets of the original transplant population. The presence of focal tumors within some outgrowths suggested that the transplanted cells were, indeed, premalignant.

Growth Regulation. The growth properties of these premalignant foci were tested further by isolating and transplanting zone 4 foci into intact (noncleared), inguinal glands of mice 4 weeks of age. After 10 weeks, the growing ducts and the transplants converged near the

lymph node (Fig. 5). The ducts and transplanted tissues stopped growing without overlapping. The transplanted transgenic mammary outgrowths displayed the expected, noninvasive, hyperplastic morphology. The host, nontransgenic epithelium had no subgross or microscopic evidence of hyperplasia. These results indicate that the transplanted hyperplasias obey normal tissue regulation and that transgene expression does not exert a paracrine influence over the normal gland (Fig. 5). Failure of transplanted foci to grow *s.c.* or overgrow the host mammary gland confirms that their growth was restricted to the mammary fat pad and that the cells were not malignant.

HPO Lines. The biology of zone 4 hyperplastic lesions was more thoroughly studied by establishing five different HPO lines (Table 2). These lines are currently in the eighth transplant generation. Their growth, without regression, documents that they were immortalized (7). Their malignant potential was tested by *s.c.* transplanting HPO tissue into syngeneic recipient animals. These ectopic (*s.c.*) transplants did not progress to tumors, providing strong evidence they were not malignant. However, all lines gave rise to areas of atypical hyperplasia and eventually developed tumors within the recipient fat pad, indicating that the HPO lines represent premalignant tissues. The tumors that developed within these HPOs grew in ectopic sites and metastasized, confirming that they were malignant.

Heterogeneity of HPO Lines. Although all isolated HPO lines expressed *PyV-mT* protein (data not shown), their potential for malignant progression as well as the subgross morphology of the outgrowth lines were quite heterogeneous. Two lines had a high incidence of malignant transformation after 14 weeks, and the other three had a low incidence (Table 2). Additionally, pulmonary metastases were found in the lungs of mice bearing tumors arising from four of five transplant lines (data not shown). The difference in tumor latencies implies heterogeneity among the premalignant lesions that arise within the *PyV-mT* mammary gland.

DISCUSSION

Genetically engineered mouse models have become popular in the field of cancer research because they give researchers the unique opportunity to investigate the multiple aspects of cancer within an intact organism. Analysis of these mice has already provided insights into mechanisms of oncogenesis and metastasis (15, 39, 40). However, basic studies of the biology and pathology of premalignant lesions have generally lacked mammary transplantation experiments that provide important information about their growth potential (5, 6). Because early detection and intervention in human breast disease are critical to cancer prevention, the attributes of putative precursor lesions in model systems need to be carefully characterized and vali-

Table 2 Tumor incidence and morphology of hyperplastic outgrowth lines

Zone-4 lesions from mice 9 weeks of age were serially transplanted to gland-cleared recipients 4 weeks of age. After four passages, the tumor incidence for each of the five indicated HPO Lines (A–E) was measured at 14 and 21 weeks and is reported as the number of fat pads with tumor(s)/total number of fat pads with transplants. HPO morphological characteristics are reported as cystic or LA (lobuloalveolar), or both.

HPO line	Tumor incidence		Time (wk)	Morphological characteristics
	Fat pads with tu/transplanted fat pads (%)			
A	14/20 (70)		14	cystic/LA
B	0/17 (0)		14	LA/cystic
	11/17 (64.7)		21	
C	3/20 (15)		14	cystic/LA
	11/18 (61.1)		21	
D	0/18 (0)		14	LA
	13/18 (72.2)		21	
E	14/20 (70)		14	LA
	18/20 (90)		21	

dated by direct comparison with human lesions. Here we provide a comprehensive characterization of premalignant PyV-mT mammary lesions, including mammary transplantation experiments and immunohistochemical stains commonly used in both mouse and human histopathology. Our studies are intended to provide a basis for direct comparisons with other models and with human breast disease (6).

The similarities between PyV-mT premalignant lesions and many types of human atypical hyperplasias emphasize the value of this model system. Like their human counterparts, they were morphologically heterogeneous, with highly proliferative focal areas containing atypical nuclei. They had abnormal microvasculature, lacked an organized myoepithelium, and remained within an intact basement membrane. Furthermore, they expressed differentiation markers that were not expressed in tumors. Although they commonly expressed ER, they never expressed detectable PgR. The accumulation of p53 was seldom detected. It is noteworthy that PyV-mT and Ki-67 expression were concentrated at the periphery of MIN lesions, suggesting that transgene expression stimulated growth.

Transgenic tumors were distinct from MIN lesions in several respects. The tumors were less differentiated than MIN lesions; they had larger, more pleomorphic nuclei; they lacked a basement membrane; they had increasingly abnormal vasculature; and they were frequently metastatic. PyV-mT expression was variable in the tumors, suggesting that transgene expression is important for initiation but not maintenance of the malignant phenotype.

The precursor lesions and tumors would be considered high grade as scored by the morphological criteria used by the Scarff-Bloom-Richardson (SBR) or Elston-Ellis grading systems. Their gene expression pattern determined by IHC suggests high-grade, undifferentiated lesions when compared with the common forms of MIN and breast cancer of no specific type found in humans. However, detailed comparisons will require the completion of our projected detailed analysis of the various HPO lines. The data presented will permit us to compare the biological, morphological, and molecular attributes of the individual lines with those of the human disease. The results of our test-by-transplantation experiments underscore the value of these experiments in the characterization of MIN in mouse models. The early onset of palpable mammary masses supported the hypothesis that expression of the *PyV-mT* transgene alone might be sufficient for tumorigenesis, and therefore these mice represented a single-step model of transformation (13). The biological studies described herein have proven tumorigenesis is, indeed, a multistep process in this model. A similar literature controversy exists regarding whether transgenic MMTV/activated *neu* mice are a model for single step or multistep neoplastic progression (14, 41). Biological studies similar to those described here would likely resolve this issue.

The HPO lines produced in this study represent a new tool for the study of intermediate stages of PyV-mT-induced malignant progression. Several characteristics of these lines make them ideal for the detailed studies required to define the molecular pathways necessary to develop a malignant phenotype. The HPO lines produced in this study have stable and documented predictable growth behavior. The difference in the tumor latencies of the lines implies heterogeneity among the PyV-mT-induced premalignant hyperplasias. Likewise, human breast hyperplasias are associated with variable malignancy risk. In human tumor progression studies, it is not possible to definitively determine from which hyperplasia a given tumor developed. Thus, comparisons of gene expression patterns in human premalignant and malignant counterparts are difficult. The HPO lines make it possible to isolate and compare premalignant tissue and the tumors arising within that same tissue. These lines will facilitate investigations that focus on specific molecular changes related to malignancy, such as signaling-pathway alterations that occur during malignant

progression. The *PyV-mT* transgene activates the Erb-B2/PI3 kinase pathway that is frequently dysregulated in human breast cancers (42). The HPO lines thereby enhance the utility of the *PyV-mT* transgenic model by making accessible the full range of events occurring in multistep mammary tumorigenesis, from the inception of the lesion to the development of pulmonary metastasis.

The predictable tumor latencies of the HPO lines will also facilitate preclinical studies testing therapeutic agents designed to arrest or reverse tumor progression at the premalignant stage. The transplantable nature of the HPO lines facilitates experiments testing the effects of stromal components on tumor progression. The HPO lines can be transplanted into the cleared mammary fat pads of genetically engineered mice lacking or overexpressing factors external to the mammary epithelium.

Meaningful information needed to accurately predict the biological outcome of hyperplastic lesions in humans will be gained by integrating molecular data with pathobiological findings, which, together, provide insight into the behavior of premalignant tissues as well as their response to therapeutics (5). Because investigations of the biological potential of human atypical hyperplasias are limited to retrospective epidemiological analysis, mouse models of MIN are particularly valuable because they are amenable to prospective test-by-transplantation. More attention to the biological growth properties of premalignant lesions in these systems will provide essential clues for unraveling the mysteries of tumor progression.

ACKNOWLEDGMENTS

We thank Bill Muller for creating the transgenic mice and for helpful discussion, Chris Carroll for genotyping and management of the mouse colony, Judy E. Walls for the histology and IHC, Drs. Raph Guzman and Richard T. Lin for expert advice on transplantation, Dr. Noel Weidner for microvascular density advice, Dr. Robert Oshima for PyV-mT RNA probes, and Profs. G. Shyamala Harris and Nissi Varki for thoughtful discussions.

REFERENCES

1. Page, D. L., Jensen, R. A., and Simpson, J. F. Routinely available indicators of prognosis in breast cancer. *Breast Cancer Res. Treat.*, *51*: 195–208, 1998.
2. Simpson, J. F., and Page, D. L. The role of pathology in premalignancy and as a guide for treatment and prognosis in breast cancer. *Semin. Oncol.*, *23*: 428–435, 1996.
3. Fitzgibbons, P. L., Page, D. L., Weaver, D., Thor, A. D., Allred, D. C., Clark, G. M., Ruby, S. G., O'Malley, F., Simpson, J. F., Connolly, J. L., Hayes, D. F., Edge, S. B., Lichter, A., and Schnitt, S. J. Prognostic factors in breast cancer. College of American Pathologists Consensus Statement 1999. *Arch. Pathol. Lab. Med.*, *124*: 966–978, 2000.
4. Medina, D. The mammary gland: a unique organ for the study of development and tumorigenesis. *J. Mammary Gland Biol. Neoplasia*, *1*: 5–19, 1996.
5. Cardiff, R. D., Moghanaki, D., and Jensen, R. A. Genetically engineered mouse models of mammary intraepithelial neoplasia. *J. Mammary Gland Biol. Neoplasia*, *5*: 243–244, 2000.
6. Cardiff, R. D., Anver, M. R., Gusterson, B. A., Heninhausen, L., Jensen, R. A., Merino, M. J., Rehm, S., Russo, J., Tavassoli, F. A., Wakefield, L. M., Ward, J. M., and Green, J. E. The mammary pathology of genetically engineered mice: the consensus report and recommendations from the Annapolis meeting. *Oncogene*, *19*: 968–988, 2000.
7. Cardiff, R. D. Protoneoplasia: the molecular biology of murine mammary hyperplasia. *Adv. Cancer Res.*, *42*: 167–190, 1984.
8. Amundadottir, L. T., Merlino, G., and Dickson, R. B. Transgenic mouse models of breast cancer. *Breast Cancer Res. Treat.*, *39*: 119–135, 1996.
9. Dankort, D., and Muller, W. Signal transduction in mammary tumorigenesis: a transgenic perspective. *Oncogene*, *19*: 1038–1044, 2000.
10. Siegel, P. M., Hardy, W. R., and Muller, W. J. Mammary gland neoplasia: insights from transgenic mouse models. *Bioessays*, *22*: 554–563, 2000.
11. Cardiff, R. D., and Muller, W. J. Transgenic mouse models of mammary tumorigenesis. *Cancer Surv.*, *16*: 97–113, 1993.
12. Guy, C. T., Cardiff, R. D., and Muller, W. J. Activated *neu* induces rapid tumor progression. *J. Biol. Chem.*, *271*: 7673–7678, 1996.
13. Guy, C. T., Cardiff, R. D., and Muller, W. J. Induction of mammary tumors by expression of *polyomavirus middle T* oncogene: a transgenic mouse model for metastatic disease. *Mol. Cell Biol.*, *12*: 954–961, 1992.
14. Muller, W. J., Sinn, E., Pattengale, P. K., Wallace, R., and Leder, P. Single-step induction of mammary adenocarcinoma in transgenic mice bearing the activated *c-neu* oncogene. *Cell*, *54*: 105–115, 1988.

15. Webster, M. A., and Muller, W. J. Mammary tumorigenesis and metastasis in transgenic mice. *Semin. Cancer Biol.*, *5*: 69–76, 1994.
16. Williams, R. L., Courtneidge, S. A., and Wagner, E. F. Embryonic lethality and endothelial tumors in chimeric mice expressing polyoma virus middle T oncogene. *Cell*, *52*: 121–131, 1988.
17. Cardiff, R. D. The biology of mammary transgenes: five rules. *J. Mammary Gland Biol. Neoplasia*, *1*: 61–73, 1996.
18. DeOme, K. B., Faulkin, L. J. J., Bern, H. A., and Blair, P. B. development of mammary tumors from hyperplastic alveolar nodules transplanted into gland-free mammary fat pads of female C3H mice. *Cancer Res.*, *19*: 515–525, 1959.
19. Rasmussen, S. B., Young, L. J. T., and Smith, G. H. P. Preparing mammary gland whole mounts from mice. In: M. M. Ip and B. B. Asch (eds.), *Methods in Mammary Gland Biology and Breast Cancer Research*, pp. 75–85. New York: Kluwer Academic/Plenum Publishing Corp., 2000.
20. Wall, R. J., Pursel, V. G., Shamay, A., McKnight, R. A., Pittius, C. W., and Hennighausen, L. High-level synthesis of a heterologous milk protein in the mammary glands of transgenic swine. *Proc. Natl. Acad. Sci. USA*, *88*: 1696–1700, 1991.
21. Shyamala, G., Barcellos-Hoff, M. H., Toft, D., and Yang, X. *In situ* localization of progesterone receptors in normal mouse mammary glands: absence of receptors in the connective and adipose stroma and a heterogeneous distribution in the epithelium. *J. Steroid Biochem. Mol. Biol.*, *63*: 251–259, 1997.
22. Hirsch, V., Dapolito, G., Johnston, P., Elkins, W., London, W., Montali, R., Goldstein, S., and Brown, C. Induction of AIDS by simian immunodeficiency virus from an African green monkey: species-specific variation in pathogenicity correlates with the extent of *in vivo* replication. *J. Virol.*, *69*: 955–967, 1995.
23. Young, L. J. T. The cleared mammary fat pad and the transplantation of mammary gland morphological structures and cells. In: M. M. Ip and B. B. Asch (eds.), *Methods in Mammary Gland Biology and Breast Cancer Research*, pp. 67–74. New York, Kluwer Academic/Plenum Publishers, 2000.
24. Di Carlo, E., Diodoro, M. G., Boggio, K., Modesti, A., Modesti, M., Nanni, P., Forni, G., and Musiani, P. Analysis of mammary carcinoma onset and progression in *HER-2/neu* oncogene transgenic mice reveals a lobular origin. *Lab. Invest.*, *79*: 1261–1269, 1999.
25. Neznanov, N., Man, A. K., Yamamoto, H., Hauser, C. A., Cardiff, R. D., and Oshima, R. G. A single targeted *Ets2* allele restricts development of mammary tumors in transgenic mice. *Cancer Res.*, *59*: 4242–4246, 1999.
26. Brothrick, I., Robson, C. N., Browell, D. A., Shenfine, J., White, M. D., Cunliffe, W. J., Shenton, B. K., Egan, M., Webb, L. A., Lunt, L. G., Young, J. R., and Higgs, M. J. Cytokeratin expression in breast cancer: phenotypic changes associated with disease progression. *Cytometry*, *32*: 301–308, 1998.
27. Hennighausen, L., McKnight, R., Burdon, T., Baik, M., Wall, R. J., and Smith, G. H. Whey acidic protein extrinsically expressed from the mouse mammary tumor virus long terminal repeat results in hyperplasia of the coagulation gland epithelium and impaired mammary development. *Cell Growth Differ.*, *5*: 607–613, 1994.
28. Brown, L. F., Berse, B., Van de Water, L., Papadopoulos-Sergiou, A., Perruzzi, C. A., Manseau, E. J., Dvorak, H. F., Senger, D. R. Expression and distribution of osteopontin in human tissues: widespread association with luminal epithelial surfaces. *Mol. Biol. Cell*, *3*: 1169–1180, 1992.
29. Pierga, J. Y., Leroyer, A., Viehl, P., Mosseri, V., Chevillard, S., and Magdelénat, H. Long term prognostic value of growth fraction determination by Ki-67 immunostaining in primary operable breast cancer. *Breast Cancer Res. Treat.*, *37*: 57–64, 1996.
30. Brown, R. W., Allred, C. D., Clark, G. M., Osborne, C. K., and Hilsenbeck, S. G. Prognostic value of Ki-67 compared to S-phase fraction in axillary node-negative breast cancer. *Clin. Cancer Res.*, *2*: 585–592, 1996.
31. Allred, D. C., Harvey, J. M., Berardo, M., and Clark, G. M. Prognostic and predictive factors in breast cancer by immunohistochemical analysis. *Mod. Pathol.*, *11*: 155–168, 1998.
32. Parl, F. F., Schmidt, B. P., Dupont, W. D., and Wagner, R. K. Prognostic significance of estrogen receptor status in breast cancer in relation to tumor stage, axillary node metastasis, and histopathologic grading. *Cancer (Phila.)*, *54*: 2237–2242, 1984.
33. Reiner, A., Neumeister, B., Spona, J., Reiner, G., Schemper, M., and Jakesz, R. Immunocytochemical localization of estrogen and progesterone receptor and prognosis in human primary breast cancer. *Cancer Res.*, *50*: 7057–7061, 1990.
34. Jarasch, E. D., Nagle, R. B., Kaufmann, M., Maurer, C., and Bocker, W. J. Differential diagnosis of benign epithelial proliferations and carcinomas of the breast using antibodies to cytokeratins. *Hum. Pathol.*, *19*: 276–289, 1988.
35. Pellegrino, M. B., Asch, B. B., Connolly, J. L., and Asch, H. L. Differential expression of keratins 13 and 16 in normal epithelium, benign lesions, and ductal carcinomas of the human breast determined by the monoclonal antibody Ks8.12. *Cancer Res.*, *48*: 5831–5836, 1988.
36. Smith, G. H., Mehrel, T., and Roop, D. R. Differential keratin gene expression in developing, differentiating, preneoplastic, and neoplastic mouse mammary epithelium. *Cell Growth Differ.*, *4*: 161–170, 1990.
37. Page, D. L., Jensen, R. A., and Simpson, J. F. Premalignant and malignant disease of the breast: the roles of the pathologist. *Mod. Pathol.*, *11*: 120–128, 1998.
38. Allred, D. C., O'Connell, P., Fuqua, S. A., and Osborne, C. K. Immunohistochemical studies of early breast cancer evolution. *Breast Cancer Res. Treat.*, *32*: 13–18, 1994.
39. Pattengale, P. K., Stewart, T. A., Leder, A., Sinn, E., Muller, W., Tepler, I., Schmidt, E., and Leder, P. Animal models of human disease. Pathology and molecular biology of spontaneous neoplasms occurring in transgenic mice carrying and expressing activated cellular oncogenes. *Am. J. Pathol.*, *135*: 39–61, 1989.
40. Hanahan, D. Transgenic mice as probes into complex systems. *Science (Wash. DC)*, *246*: 1265–1275, 1989.
41. Bouchard, L., Lamarre, L., Tremblay, P. J., and Jolicoeur, P. Stochastic appearance of mammary tumors in transgenic mice carrying the *MMTV/c-neu* oncogene. *Cell*, *57*: 931–936, 1989.
42. Gershtein, E. S., Shatskaya, V. A., Ermilova, V. D., Kushlinsky, N. E., and Krasil'nikov, M. A. Phosphatidylinositol 3-kinase expression in human breast cancer. *Clin. Chim. Acta*, *287*: 59–67, 1999.

Cancer Research

The Journal of Cancer Research (1916–1930) | The American Journal of Cancer (1931–1940)

Transgenic *Polyoma Middle-T* Mice Model Premalignant Mammary Disease

Jeannie E. Maglione, Drew Moghanaki, Lawrence J. T. Young, et al.

Cancer Res 2001;61:8298-8305.

Updated version Access the most recent version of this article at:
<http://cancerres.aacrjournals.org/content/61/22/8298>

Cited articles This article cites 37 articles, 11 of which you can access for free at:
<http://cancerres.aacrjournals.org/content/61/22/8298.full#ref-list-1>

Citing articles This article has been cited by 50 HighWire-hosted articles. Access the articles at:
<http://cancerres.aacrjournals.org/content/61/22/8298.full#related-urls>

E-mail alerts [Sign up to receive free email-alerts](#) related to this article or journal.

Reprints and Subscriptions To order reprints of this article or to subscribe to the journal, contact the AACR Publications Department at pubs@aacr.org.

Permissions To request permission to re-use all or part of this article, use this link
<http://cancerres.aacrjournals.org/content/61/22/8298>.
Click on "Request Permissions" which will take you to the Copyright Clearance Center's (CCC) Rightslink site.